



Renal Cell Carcinoma with Sarcomatoid and Rhabdoid Dedifferentiation: Clinico Pathological Significance- Review

Sunil V. Jagtap¹, Shubham S. Jagtap², Harshkumar Macchi¹, Pranjal Shah¹, Devika Borade¹

Cite this article: Jagtap SV, Jagtap SS, Macchi H, Shah P, Borade D: Renal Cell Carcinoma with Sarcomatoid and Rhabdoid Dedifferentiation: Clinico Pathological Significance- Review. Ann Urol Oncol 2024, 7: 16. <https://doi.org/10.32948/auo.2024.08.22>

Abstract

Introduction Sarcomatoid and/or rhabdoid dedifferentiation are rare histopathological findings which may be heterogeneous in renal cell carcinoma. Sarcomatoid renal cell carcinoma shows marked cytologic atypia and containing enlarged pleomorphic and malignant spindle cells reminiscent of sarcoma. It is highly aggressive with a high metastatic potential and extremely poor prognosis.

Case report A 78-year-old male presented with complaints hematuria, pain abdomen, burring maturation of 2 months duration. The patient had a history of hypertension and diabetes mellitus. Computed tomography revealed a well-defined lobulated, exophytic ball-type, isodense lesion, measuring (~ 7.8 x 7.5 x 11.0 cm) arising from mid and lower poles of right kidney involving renal sinus. Features were suggestive of renal cell carcinoma. The patient underwent a right radical nephrectomy. On histopathological findings reported as clear cell RCC, sarcomatoid and rhabdoid dedifferentiation, Fuhrman grade IV. There was no evidence of any metastasis. The immunochemistry was positive for Paired box 8 (PAX8), Carbonic anhydrase 9 (CA9). The BAP1: BRCA1 Associated Protein-1 was retained. **Conclusion**-Herewith present an uncommon case of highly aggressive tumor clear cell RCC sarcomatoid and rhabdoid differentiation for its clinical, radioimaging, histopathological and immunohistochemistry significance with review.

Key words renal tumors, renal cell carcinoma, rhabdoid differentiation, sarcomatoid differentiation, paired box 8 (PAX8), carbonic anhydrase 9 (CA9)

1. Department of Pathology, KVV Deemed to be University, Krishna Institute of Medical Sciences, Karad, India.

2. Department of Medicine, KVV Deemed to be University, Krishna Institute of Medical Sciences, Karad, India.

Correspondence: Sunil V. Jagtap (Department of Pathology, KVV, Krishna Institute of Medical Sciences, Deemed University, Karad-415110 Maharashtra, India; Email: drsvjagtap@gmail.com)

Introduction

Renal cell carcinomas (RCCs) is among the 10 most common cancer diagnoses in the United States, with over 80,000 new cases expected to be diagnosed in 2024 alone [1]. There are two types of dedifferentiation observed in RCC, sarcomatoid and rhabdoid dedifferentiation. These are not considered as histologic subtype of RCC; instead, they may occur within the setting of most RCC histologic subtypes.

The sarcomatoid renal cell carcinomas (SRCC) represents 5%–8% of RCCs and may arise from any subtypes of RCC.

Rhabdoid features is observed rarely in adult RCC. Rhabdoid features is noted in various types of high-grade sarcomas, such as synovial sarcomas, extraskeletal myxoid chondrosarcoma, and leiomyosarcoma [2].

Recent molecular and genetic evidence suggest that sarcomatoid component is transformed from a common progenitor of the associated RCC and the TP53 gene plays a pivotal role in this process. The sarcomatoid dedifferentiation in sarcomatoid component has shown increased incidence of alterations in TP53, CDKN2A, and the Hippo pathway.

In the literature clear cell RCC with rhabdoid features histopathologic shows very few reports. Herewith we report a rare case of clear cell RCC, sarcomatoid and rhabdoid dedifferentiation, Fuhrman grade IV in right nephrectomy and literature review.

Case Report

A 78-year-old male presented to hospital with complaints hematuria, pain abdomen, burring maturation of 2 months duration. On abdominal examination firm palpable mass was noted. The patient had a history of hypertension and diabetes mellitus and on medications for last two years. His physical examination was unremarkable. The laboratory workup was within normal limits. Computed tomography abdomen pelvis revealed a well-defined lobulated, exophytic ball-type, isodense lesion, measuring (~ 7.8 x 7.5 x 11.0 cm; AP x T x CC) arising from mid and lower poles of right kidney involving renal sinus fat and it was seen infiltrating into the adjacent calyces and renal pelvis (**Figure 1**). The lesion showed heterogenous post-contrast enhancement in late arterial phase and washout of contrast in subsequent phases. Peri-nephric fat starringing noted with thickening. The lesion was seen abutting postero-inferior aspect of segment V of right lobe of liver with maintained fat planes. Medially the lesion was seen extending into the entire right renal vein (~3.4 x 2.0 cm) upto its confluence into IVC (for a length of ~ 1.5 cm). Tumor thrombus in renal vein was in contact with distal renal artery and also encasing its branches was noted. Posteriorly the lesion was seen abutting posterior renal fascia (zuckerandl fascia) with focal loss of fat planes. Multiple dilated vascular channels were seen along the posterolateral margin of the mass No evidence of calcification/fat within the lesion. A calcified plaque at noted at the origin of right renal artery causing its luminal comprimise. Rest of the kidney and ureter appear normal and show normal contrast opacification and excretion. Features were suggestive of renal cell carcinoma. Liver, intrahepatic biliary tracts, subphrenic spaces, portal vein and CBD were normal. Gall bladder was well distended and showed a hyperdense calculus, measuring (~16 x 15 mm). Left kidney was normal in size, shape, contour, axis and parenchymal attenuation. No lymphadenopathy. No ascites. No pleural effusion was noted.

The patient underwent a right radical nephrectomy. We received a specimen labelled as Right radical nephrectomy with IVC cuff excision, totally measuring 17 x 13 x 9 cm and weighs 750 grams with attached perinephric fat. External surface of the kidney is

grey brown, bosselated and covered with intact renal capsule. Cut surface showed a variegated, firm, grey white to yellowish tumor measured 9 x 7 x 5 cm arising in the mid and lower pole of the kidney (**Figure 2**), with areas of hemorrhage, necrosis, calcification, cystic degeneration, and satellite nodules. On serial sectioning of the perenephric fat it was unremarkable. On histopathology reported as clear cell RCC with sarcomatoid and rhabdoid diiferentiation, 42% and 21% respectively, Fuhrman grade IV (**Figure 3, 4, 5**). Tumor grade was IV (Grading as per International Society of Urologic Pathology (ISUP). Tumor showed predominantly solid and tubular pattern with extreme nuclear pleomorphism, with prominent nucleoli, scattered multinucleated giant cells. Extensive area of hemorrhage and necrosis noted. Focal proliferation of vascular channels were seen. Tumor is reaching upto renal capsule and renal pelvis. Renal artery, renal vein, perinephric fat, ureter were free from tumor. The immunochemistry was positive for PAX8, Carbonic Anhydrase 9 (CA9). The BAP1: BRCA1 Associated Protein-1 was retained. In this case right radical nephrectomy was done, the tumor was localised and there was no metastatis. Patient was advised regular follow up.

Discussion

The term sarcomatoid RCC was used by Farrow et al. because they believed these tumors were metaplastic transformation of carcinoma [3]. Sarcomatoid dedifferentiation is an uncommon feature that can occur in most histological subtypes of renal cell carcinomas. Sarcomatoid renal cell carcinoma is a highly aggressive tumor. It is not a distinct histologic entity as it can be found in any subtypes of renal cell carcinoma. Since sarcomatoid transformation can be present in any RCC subtypes, in current classification schemes, sarcomatoid RCC is not a

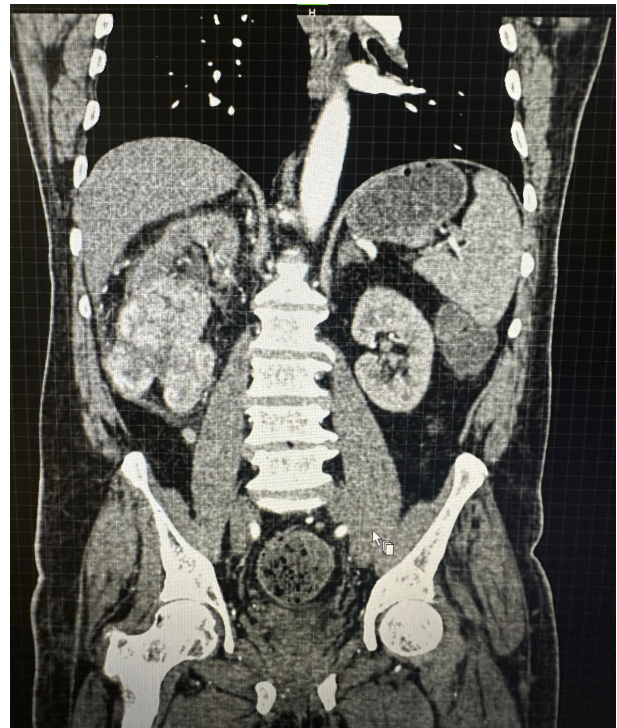

Figure 1. CT scan abdomen pelvis showing well-defined lobulated, exophytic, isodense lesion arising from mid and lower poles of right kidney.



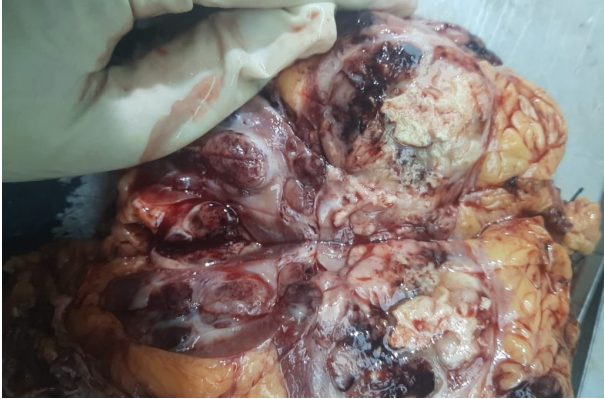

Figure 2. Right radical nephrectomy specimen showing tumor measured 9 x7 x 5 (cm). The cut surface revealed a variegated, solid, firm, greyish white mass with areas of cysts, hemorrhage and necrosis.

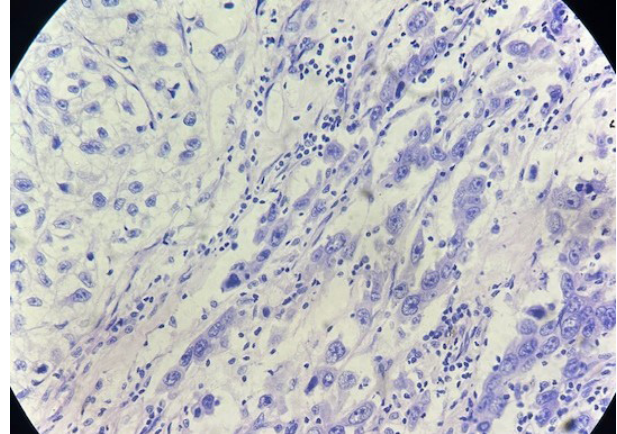

Figure 4. Photomicrograph showing clear cell renal cell carcinoma with spindle cell sarcomatoid differentiation, (Hematoxylin–Eosin stain, 100×).

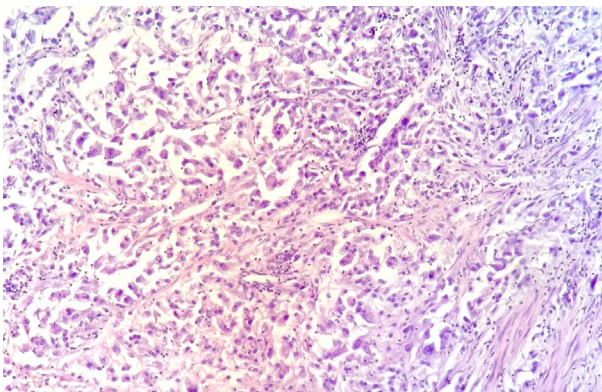

Figure 3. Photomicrograph showing clear cell renal cell carcinoma with spindle cell sarcomatoid differentiation, (Hematoxylin–Eosin stain, 40×).

distinct pathologic subtype of RCC, rather a specific histologic feature. Sarcomatoid dedifferentiation is thought to occur in 5% of patients with RCC. The patients in stage IV RCC have sarcomatoid RCC in approximal 15% of cases [4].

RCC with sarcomatoid differentiation

These typically has biphasic features with an epithelial component and a sarcomatoid component. The tumor shows an atypical, spindle cells with marked nuclear pleomorphism. Scattered tumor giant cells may be noted.

The areas of sarcomatoid dedifferentiation may be heterogenous or uniform and may display fibrosarcoma-like, pleomorphic undifferentiated sarcoma. RCC with sarcomatoid differentiation more frequently has larger tumor size, higher risk of necrosis and higher tumor stage and histopathological grade [5].

Chevillat JC, et al. done an analysis of associations with patient outcome, observed that the presence of sarcomatoid RCC is significantly associated with poor outcome even in Fuhrman grade IV clear cell RCC [6].

de Peralta-Venturina et al. noted that the amount of sarcomatoid

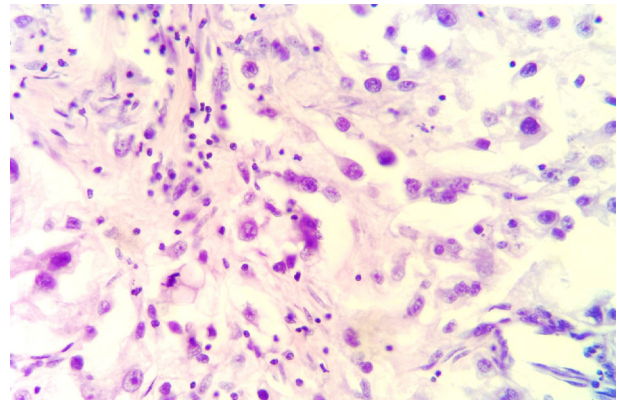

Figure 5. RCC with rhabdoid differentiation, (Hematoxylin–Eosin stain, 100×).

component varied with a mean of 40%–50% [7].

Shuch et al. found that an increased percentage of sarcomatoid component is associated with a worse prognosis [4].

Renal cell carcinoma with rhabdoid differentiation: (RCC-R)

In the literature there are 280 reported cases of RCC-R. This is second case of RCC-R reported from Indian subcontinent.

It is a recently described variant of RCC. Rhabdoid morphology is classically defined as sheets clusters or discohesive rhabdoid cells of variably cohesive, large epithelioid cells with eccentrically placed vesicular nuclei, prominent nucleoli and large paranuclear intracytoplasmic inclusions with densely eosinophilic cytoplasm. Abrupt transition between conventional clear cell carcinoma and rhabdoid morphology is noted on microscopy. Rhabdoid dedifferentiation was observed in 5% of patients with RCC in a pathologic series [8].

Rhabdoid differentiation refers to the development of cancer cells that resemble rhabdomyoblasts and may involve anywhere from 5% to 90% of the tumor. Rhabdoid dedifferentiation has many parallels to sarcomatoid differentiation, but it is a distinct entity with significantly less known about the biology and therapeutic implications.

Table 1. Review cases of clear cell renal cell carcinoma with rhabdoid differentiation.

Authors	Cases	Duration	Histopathological diagnosis	Age (Year)	Male / Female	Renal side; Right/left	Main clinical presentation	Surgical procedure	ISUP grade of RCC
Przybycin, Christopher G. et al. [11]	76	2014	cRCC with rhabdoid differentiation	-	-	-	flank pain, hematuria, wt loss	Nephrectomy	3-4
Milena Potić Floranović, et al. [24]	2	2020	Papillary RCC rhabdoid differentiation and c RCC	83 and 63	male	right	abdominal pain and microscopic haematuria	Radical nephrectomy	2 and 4
Xiaoqun Yang, et al. [25]	10	2015	cRCC with rhabdoid differentiation	51-77	7 / 3	6/4	flank pain	Radical nephrectomy	3-4
Zhang BY, et al. [26]	111	2015	RCC with rhabdoid differentiation	-	-	-	flank pain, haematuria, abdominal pain	Radical nephrectomy	4
Carmen M. Perrino, et al. [27]	60	Jan1989 to Aug 2013	RCC with rhabdoid differentiation	42 to 73	30/30	-	haematuria, abdominal pain	Nephrectomy	3-4
Krishnamoorthy V, et al. [28]	1	2016	cRCC with rhabdoid differentiation	52	male	left	weight loss, hypertensive	Lower pole partial nephrectomy	4
Arash Samiei, et al. [29]	36/12	2008 to 2016	RCC with rhabdoid and sarcomatoid differentiation	47-88	8/4	-	haematuria, abdominal pain, wt loss	Nephrectomy and TKi	4
Xavier Leroy, et al. [30]	14	1999 -2005	Adult RCC with rhabdoid features	32-77	6/8	8/6	flank discomfort, hematuria	Radical nephrectomy	3/4
B. Shannon, et al. [31]	1	2003	chromophobe RCC with Rhabdoid differentiation	76	male	right	right flank pain	Radical nephrectomy	3
S Fukata, et al. [32]	1	2009	RCC with rhabdoid and sarcomatoid change	54	female	left	left flank pain and macrohematuria	Left radical nephrectomy	4
Divya A. et al. [33]	2	2016	cRCC with rhabdoid differentiation	59 and 65	male	right	loss of appetite, pain abdomen, haematuria	Radical nephrectomy	3/4
Ryuji Matsumoto, et al. [34]	2	2015	cRCC with rhabdoid features	76 and 76	Male and female	right	hematuria	Radical nephrectomy	4
Sunil V. Jagtap (present case)	1	2024	cRCC with rhabdoid and sarcomatoid differentiation	78	male	right	hematuria, pain, and burring maturation	Radical nephrectomy	4

cRCC: clear cell Renal Cell Carcinoma, ISUP: International Society of Urological Pathology, ICI: Immune checkpoint inhibitors, TKI: Tyrosine kinase inhibitors.

IHC and Molecular study

In ccRCC, rhabdoid differentiation is most frequently observed. Also noted in a variety of variant histologic subtypes, including papillary, collecting duct carcinoma, and chromophobe

[9]. Majority of cases positive for vimentin, EMA, pan CK, p53, CAIX, PAX2, PAX8, CD10, NSE, PAS. RCC with rhabdoid features shows an aggressive neoplasm with overexpression of p53 [10].

Recently, Przybycin et al. presented a clinicopathologic analysis of the largest series (76 cases) of RCC with rhabdoid differentiation

and noted rhabdoid differentiation is associated with aggressive behavior in renal cell carcinoma [11].

Clear cell renal cell carcinoma with rhabdoid differentiation shows metastases in up to 70% of cases, and the cancer specific mortality rate is 40% to 50%.

In our case cc RCC with both sarcomatoid and rhabdoid dedifferentiation was noted 32% and 25% respectively.

Grade 4 is considered in any of the three following features: (a) presence of tumor giant cells and/or marked nuclear pleomorphism, (b) sarcomatoid carcinoma, or (c) carcinoma showing rhabdoid differentiation.

The differential diagnoses for RCC with sarcomatoid differentiation are pleomorphic undifferentiated sarcoma, primary renal leiomyosarcoma, fibrosarcoma, and malignant peripheral nerve sheath tumor [12].

The immunohistochemistry markers associated with a renal origin of the tumor includes CD10, CAIX and PAX8 are usually observed in sarcomatoid RCC. On immunohistochemistry epithelial markers in tumor cells are positive for cytokeratin AE1, AE3, and Vimentin strongly and diffusely positive in clear cell carcinoma as well as in spindle cell and rhabdoid components. It is important to note that sarcomatoid transformation can lead to loss of renal cell carcinoma markers, particularly CAIX, CD10 and PAX8.

Patients with renal cell carcinoma with sarcomatoid dedifferentiation shows genomic characterization of alterations in TP53 (42.3%), CDKN2A (26.9%), and NF2 (19.2%) more common than in ccRCC without dedifferentiation, and TP53 and NF2 alterations were mutually exclusive [13].

Treatment update and prognosis

The treatment approach to sarcomatoid and rhabdoid differentiation RCC has changed dramatically over the last decades. As sarcomatoid and rhabdoid differentiation both have a poor prognosis and are considered World Health Organization (WHO)/International Society of Urological Pathology (ISUP) as grade 4 neoplasm [14]. In patients diagnosed at an early stage, surgical intervention remains the treatment of choice. The sarcomatoid differentiation has specific therapeutic options like cytotoxic chemotherapy, targeted therapy, or immune checkpoint therapy.

M. Alevizakos' study showed that the patients with sarcomatoid dedifferentiation, the 5-year disease-specific survival was 77.7%, 67.8%, 35.4%, and 3.5% for stage I, II, III, and IV disease at diagnosis [15].

The presence of even a small component of sarcomatoid differentiation was shown to independently predict poor survival. Sarcomatoid dedifferentiation treated with surgical procedure of nephrectomy. The recurrence rates are high even with optimal surgical management in patients with localized disease. Toni K. Choueiri et al. noted that the pembrolizumab treatment led to a significant improvement in disease-free survival who were at high risk for recurrence in RCCs [16, 17]. Recent data suggest sarcomatoid or rhabdoid differentiation RCC is especially responsive to immune checkpoint inhibitor based therapies.

A study by Motzer RJ, et al. showed that immune checkpoint therapy has drastically changed the treatment landscape for metastatic RCCs. It consists of immune checkpoint therapy combinations, particularly nivolumab plus ipilimumab which has shown remarkable responses [18].

Pichler R, et al. suggested new therapeutic hope strategies include vascular endothelial growth factor (VEGF)-targeted monotherapy and combined strategies with sunitinib plus gemcitabine or gemcitabine plus doxorubicin [19]. The immunohistochemistry for BAP1 serves as an adverse

clinicopathological features [20]. BAP1 loss was associated with high tumor necrosis, high Fuhrman grade of tumor, advanced pT stage, sarcomatoid dedifferentiation. In our case showed all these features.

Genomic analyses: Loss of 11p was specific for rhabdoid differentiation, with loss found in 29.4% of rhabdoid components compared with 0% of clear cell areas [21]. Molecular study shows inactivation /mutations located on chromosome 3p, tumor suppressor genes BAP1 or PBRM1 has been reported in a few cases of RCCs with rhabdoid features [22].

Sarcomatoid RCCs shown to have higher PD1 and PDL1 expression than other subtypes of RCCs. The key genomic aberrations e.g., TP53, CDKN2A, copy number changes present in sRCC which explain its aggressive clinical course and may become potential targets for therapy [23]. The nephrectomy (Table 1) and newer combinations of immune checkpoint inhibitor immunotherapies particularly nivolumab plus ipilimumab, are suggested to improved treatment responses and overall outcomes [24-34].

Conclusion

Herewith present an rare case of highly aggressive tumor clear cell RCC sarcomatoid and rhabdoid differentiation for its clinical, radioimaging, histopathological and immunohistochemistry significance with literature review. Sarcomatoid and rhabdoid are the most common forms of differentiation in RCC. The presence of a sarcomatoid or rhabdoid differentiation is closely associated with patient management and outcome. Therefore, thorough gross and histological examination is critical for observing the presence and quantity of sarcomatoid component. It can occur in clear cell or non-clear cell RCC. These are associated with an aggressive clinical course and shows a poor prognosis. The tumor necrosis, higher stage, high fuhrman grade, sarcomatoid differentiation was associated with increased risk of progression, poor prognosis and decreased overall survival.

Acknowledgements

Not applicable.

Ethical policy

All procedures performed in this study were in accordance with the ethical standards of the institutional and/or national research committee and with the 1964 Helsinki declaration and its later amendments or comparable ethical standards. Informed consent was obtained from all individual participants included in the study. Approval from institutional ethical committee was taken.

Availability of data and materials

That data is available from the corresponding author on request.

Author contributions

SVJ, SSJ: conceptualisation, data curation, formal analysis, writing original draft supervision, review and editing; HM: conceptualisation, formal analysis, review and editing; PS, DB: resources, data curation, supervision, review and editing.

Competing interests


The authors have no conflicts of interest to declare.

Funding

None.

References

- Siegel RL, Giaquinto AN, Jemal A: Cancer statistics, 2024. *CA Cancer J Clin* 2024, 74(1): 12-49.
- Mauricio A, Paláu L, Pham Tina Thu, Barnard Nicola, Merino Maria J: Primary sarcoma of the kidney with rhabdoid features. *Int J Surg Pathol* 2007, 15(4): 421-28.
- Farrow GM, Harrison EG Jr., Utz DC: Sarcomas and sarcomatoid and mixed malignant tumors of the kidney in adults. *Cancer* 1968, 22(3): 556-563.
- Shuch B, Said J, La Rochelle JC, Zhou Y, Li G, Klatte T, Kabbinaavar FF, Pantuck AJ, Belldegrun AS: Cytoreductive nephrectomy for kidney cancer with sarcomatoid histology – Is upfront resection indicated and, if not, is it avoidable? *J Urol* 2009, 182(5): 2164-2171.
- Gu L, Li H, Wang H, Ma X, Wang L, Chen L, Zhao W, Zhang Y, Zhang X: Presence of sarcomatoid differentiation as a prognostic indicator for survival in surgically treated metastatic renal cell carcinoma. *J Cancer Res Clin Oncol* 2017, 143(3): 499-508.
- Cheville JC, Lohse CM, Zincke H, Weaver AL, Leibovich BC, Frank I, Blute ML: Sarcomatoid renal cell carcinoma: An examination of underlying histologic subtype and an analysis of associations with patient outcome. *Am J Surg Pathol* 2004, 28(4): 435-441.
- de Peralta-Venturina M, Moch H, Amin M, Tamboli P, Hailemariam S, Mihatsch M, Javidan J, Stricker H, Ro JY, Amin MB: Sarcomatoid differentiation in renal cell carcinoma: A study of 101 cases. *Am J Surg Pathol* 2001, 25(3): 275-284.
- Gökden N, Nappi O, Swanson PE, Pfeifer JD, Vollmer RT, Wick MR, Humphrey PA: Renal cell carcinoma with rhabdoid features. *Am J Surg Pathol* 2000, 24(10): 1329-1338.
- SV Jagtap, A Beniwal, SS Jagtap, A Huddedar: Papillary Renal Cell Carcinoma Type-II: A Distinct clinicopathological Subtype of Renal Epithelial Neoplasm. *Ann Pathol Lab Med* 2016, 03(06): (Suppl) 279-282.
- Leroy X, Zini L, Buob D, Ballereau C, Villers A, Aubert S: Renal cell carcinoma with rhabdoid features: an aggressive neoplasm with overexpression of p53. *Arch Pathol Lab Med* 2007, 131(1): 102-106.
- Przybycin CG, McKenney JK, Reynolds JP, Campbell S, Zhou M, Karafa MT and Magi-Galluzzi C: Rhabdoid differentiation is associated with aggressive behavior in renal cell carcinoma: a clinicopathologic analysis of 76 cases with clinical follow-up. *Am J Surg Pathol* 2014, 38(9): 1260-1265.
- Jagtap SV, Jagtap S S, Agarwal G, Huddedar A: Leiomyosarcoma of the Renal Pelvis: Rare Mesenchymal Tumor. *Journal of Datta Meghe Institute of Medical Sciences University* 2021, 16(4): 746-748.
- Malouf GG, Ali SM, Wang K, Balasubramanian S, Ross JS, Miller VA, Stephens PJ, Khayat D, Pal SK, Su X, et al: Genomic characterization of renal cell carcinoma with sarcomatoid dedifferentiation pinpoints recurrent genomic alterations. *Eur Urol* 2016, 70(2): 348-357.
- Delahunt B, Cheville JC, Martignoni G, Humphrey PA, Magi-Galluzzi C, McKenney J, Egevad L, Algaba F, Moch H, Grignon DJ, et al: The International Society of Urological Pathology (ISUP) grading system for renal cell carcinoma and other prognostic parameters. *Am J Surg Pathol* 2013, 37(10): 1490-1504.
- Alevizakos M, Gaitanidis A, Nasioudis D, Msaouel P, Appleman LJ: Sarcomatoid renal cell carcinoma: population-based study of 879 patients. *Clin Genitourin Cancer* 2019, 17(3): e447-e53.
- Andrew W. Hahn, Justin Leberthal, Giannicola Genovese, Kanishka Sircar, Nizar M. Tannir, Pavlos Msaouel: The significance of sarcomatoid and rhabdoid dedifferentiation in renal cell carcinoma. *Cancer Treat Res Commun* 2022, 33: 100640.
- Choueiri TK, Tomczak P, Park SH, Venugopal B, Ferguson T, Chang YH, Hajek J, Symeonides SN, Lee JL, Sarwar N, et al: Adjuvant pembrolizumab after nephrectomy in renal-cell carcinoma. *N Engl J Med* 2021, 385(8): 683-694.
- Motzer RJ, Tannir NM, McDermott DF, Arén Frontera O, Melichar B, Choueiri TK, Plimack ER, Barthélémy P, Porta C, George S, et al: Nivolumab plus Ipilimumab versus Sunitinib in Advanced Renal-Cell Carcinoma. *N Engl J Med* 2018, 378(14): 1277-1290.
- Pichler R, Compérat E, Klatte T, Pichler M, Loidl W, Lusuardi L, Schmidinger M: Renal Cell Carcinoma with Sarcomatoid Features: Finally New Therapeutic Hope? *Cancers (Basel)* 2019, 11(3): 422.
- Kapur P, Christie A, Raman JD, Then MT, Nuhn P, Buchner A, Bastian P, Seitz C, Shariat SF, Bensalah K, et al: BAP1 immunohistochemistry predicts outcomes in a multi-institutional cohort with clear cell renal cell carcinoma. *J Urol* 2014, 191(3): 603-610.
- Perrino CM, Huchtagowder V, Evenson M, Kulkarni S, Humphrey PA: Genetic alterations in renal cell carcinoma with rhabdoid differentiation. *Hum Pathol* 2015, 46(1): 9-16.
- Peña-Llopis S, Vega-Rubín-de-Celis S, Liao A, Leng N, Pavía-Jiménez A, Wang S, Yamasaki T, Zhrebker L, Sivanand S, Spence P, et al: BAP1 loss defines a new class of renal cell carcinoma. *Nat Genet* 2012, 44(7): 751-759.
- Blum KA, Gupta S, Tickoo SK, Chan TA, Russo P, Motzer RJ, Karam JA, Hakimi AA: Sarcomatoid renal cell carcinoma: biology, natural history and management. *Nat Rev Urol* 2020, 17(12): 659-678.
- Milena Potić-Floraniović, Ana Ristić-Petrović, Filip Veličković, Milan Potić, Tanja Džopalić, Ljubinka Janković-Veličković: Rhabdoid differentiation in different types of renal cell carcinoma: A Report of Two Cases and Literature Review. *Acta facultatis medicae Naissensis* 2020, 37(1): 79-86.
- Yang X, Xi C, Jin J, Zhou L, Su J, Liu L, Liu Y: Adult renal cell carcinoma with rhabdoid differentiation: incidence and clinicopathologic features in Chinese patients. *Ann Diagn Pathol* 2015, 19(2): 57-63.
- Zhang BY, Cheville JC, Thompson RH, Lohse CM, Boorjian SA, Leibovich BC and Costello BA: Impact of rhabdoid differentiation on prognosis for patients with grade 4 renal cell carcinoma. *Eur Urol* 2015, 68(1): 5-7.
- Perrino Carmen M, Vishwanathan H, Michael E, Shashikant K, Peter A: Genetic alterations in renal cell carcinoma with rhabdoid differentiation. *Human Pathology* 2015, 46(1): 9-16.
- Krishnamoorthy V, Gowda KK, Rao RN: Incidentally detected clear cell renal cell carcinoma with rhabdoid differentiation. *Indian J Pathol Microbiol* 2016, 59(4): 507-509.
- Arash S, Pritam T, Angela S, Ralph M, John L, Jeffrey C, Shifeng M: The clinical outcome of renal cell carcinoma with rhabdoid and sarcomatoid differentiation. *J Clin Oncol* 2019, 37: 15: suppl- e16083.
- Leroy X, Zini L, Buob D, Ballereau C, Villers A, Aubert S: Renal Cell Carcinoma With Rhabdoid Features: An Aggressive Neoplasm With Overexpression of p53. *Arch Pathol Lab Med* 2007, 131(1): 102-106.
- Shannon BA, Cohen RJ: Rhabdoid differentiation of chromophobe renal cell carcinoma. *Pathology* 2003, 35(3): 228-230.
- Fukata S, Karashima T, Toi M, Kuroda N, Shuin T: Renal cell carcinoma with rhabdoid features and sarcomatoid change: a case report. *Hinyokika kiyo* 2010, 56(4): 221-223.
- Divya AA, Siddhi GS, Avinash RJ, Pallavi DB: Renal cell carcinoma with rhabdoid differentiation: A novel entity with immunohistochemical study. *Indian J Pathol Microbiol* 2016, 59(4): 565-567.
- Matsumoto R, Shinohara N, C-Hatanaka K, Kuroda N, Tsuchiya K, Maruyama S, Abe T, Nonomura K: Concurrent occurrence of renal cell carcinoma with rhabdoid features in a married couple: a case report. *BMC Res Notes* 2015, 8: 3.

 Copyright © 2024 Ann Urol Oncol. This work is licensed under a Creative Commons Attribution-NonCommercial-No Derivatives 4.0 International (CC BY-NC-ND 4.0) License.